

CT scan follow-up form 3**External CT abdominal aortic dimensions**

To be completed by trial co-ordinator with consultant radiologist

If patient creatinine levels are >150 micromols/L, contrast agent should not be used

Patient EVAR Trial ID number

Patient name _____

Date of CT scan

 / /


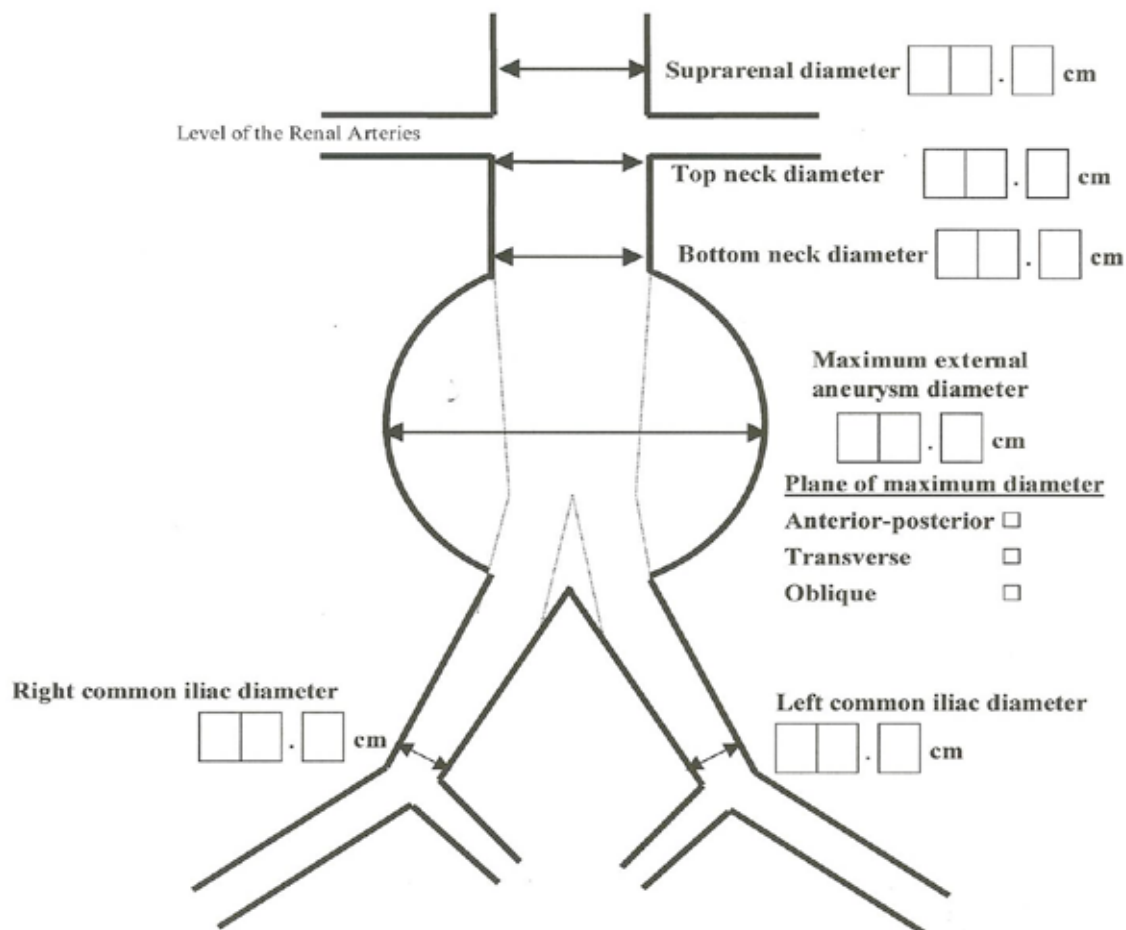

Are there any complications with the graft?

Yes No AAA not repaired **If there are complications, please complete a CT scan incidents follow-up form 4**